# **CASE REPORT**

**Open Access** 



# A case report of bacteremia manifesting as an overwhelming postsplenectomy infection due to *Streptococcus pneumoniae* post vaccination

Kosuke Hirose<sup>1</sup>, Hirohisa Okabe<sup>1,2</sup>, Tomoharu Yoshizumi<sup>1\*</sup>, Hideaki Uchiyama<sup>1</sup>, Toru Ikegami<sup>1</sup>, Norifumi Harimoto<sup>1</sup>, Shinji Itoh<sup>1</sup>, Koichi Kimura<sup>1</sup>, Hideo Baba<sup>2</sup> and Yoshihiko Maehara<sup>1</sup>

## Abstract

A 62-year-old woman was admitted for acute epigastralgia and high-grade fever of over 39 °C. The patient had undergone splenectomy for idiopathic portal hypertension 1 year ago and vaccination against *Streptococcus pneumoniae* immediately post operation. She developed localized peritoneal irritation and abdominal distension. Her serum creatinine had increased to 1.5 mg/dL and procalcitonin was 12.5 ng/ml. Computed tomography of the abdomen revealed edematous large intestine and increased ascites. From these results, the patient was considered to have spontaneous bacterial peritonitis (SBP). Vancomycin (VCM) and doripenem (DRPM) were administered to control the infection. Unexpectedly, *S. pneumoniae* was detected in the blood culture. Hence, ampicillin/sulbactam was administered after discontinuing VCM. The patient recovered without any life-threatening complications and was discharged after 10 days. In conclusion, overwhelming postsplenectomy infection (OPSI) due to *S. pneumoniae* could develop in patient with splenectomy even after vaccination. Although the bacteremia probably due to SBP and acute renal dysfunction was accompanied by OPSI, our patient recovered rapidly.

Keywords: Overwhelming postsplenectomy infection, Streptococcus pneumoniae, Spontaneous bacterial peritonitis

### Background

Overwhelming postsplenectomy infection (OPSI) is a serious disease with a high mortality rate, especially in patients with hematopoietic diseases [1]. Splenectomized patients are at a risk of developing life-threatening sepsis. Severe sepsis develops due to several risk factors such as young age at the time of splenectomy [2], short time interval from splenectomy [3], hematological disorders that necessitate splenectomy [4], and the overall immune status of the patient. Some patients with hematologic disorders fail to acquire immune protection by vaccination against *Staphylococcus pneumoniae* because the underlying severe hematological disease associated with immunosuppression inhibits proper production of immunoglobulins. However, to our knowledge, there have been no reports of patients

without any impairment in the immune response who have developed OPSI after vaccination.

Herein, we present a rare case of bacteremia probably due to spontaneous bacterial peritonitis (SBP) caused by *S. pneumoniae* after splenectomy and subsequent vaccination.

### **Case presentation**

A 62-year-old woman was admitted for acute epigastralgia and high-grade fever of over 39 °C. The patient developed abdominal distension and pitting edema on bilateral lower extremities, and showed signs of localized peritoneal irritation on admission. The laboratory data was as follows: white blood cell count,  $22.29 \times 10^3/\mu$ L; serum creatinine, 1.55 mg/dL; prothrombin time (PT) activity, 21 %; and C-reactive protein, 7.57 mg/dL (Table 1). She was diagnosed with idiopathic portal hypertension 10 years ago and had undergone splenectomy a year ago. Portal thrombosis was observed on computed tomography (CT) a week after splenectomy,



© 2016 The Author(s). **Open Access** This article is distributed under the terms of the Creative Commons Attribution 4.0 International License (http://creativecommons.org/licenses/by/4.0/), which permits unrestricted use, distribution, and reproduction in any medium, provided you give appropriate credit to the original author(s) and the source, provide a link to the Creative Commons license, and indicate if changes were made.

<sup>\*</sup> Correspondence: yosizumi@surg2.med.kyushu-u.ac.jp

<sup>&</sup>lt;sup>1</sup>Department of Surgery and Science, Graduate School of Medical Sciences, Kyushu University, Maidashi 3-1-1, Higashi-Ku, Fukuoka 812-8582, Japan Full list of author information is available at the end of the article

Table 1 Laboratory data on admission

WBC	22.29	$\times 10^3/\mu L$	Albumin	1.9	mg/dL
RBC	3.37	$\times 10^{6}/\mu L$	BUN	27	mg/dL
Hemoglobin	10.9	g/dL	Creatinine	1.55	mg/dL
Hematocrit	33.2	%	Amylase	50	U/L
Platelet	177	$\times 10^3/\mu L$	Na	135	mEq/L
PT activity	40.3	%	К	3.3	mEq/L
AST	23	U/L	Cl	98	mEq/L
ALT	15	U/L	CRP	7.57	mg/dL
ALP	223	U/L	СК	90	U/L
LDH	223	U/L	$NH_3$	77	µg/dL
γ-GTP	9	U/L	Procalcitonin	12.51	ng/mL
Total bilirubin	1.4	mg/dL	Endotoxin	<1.852	
Total protein	5.2	mg/dL			

WBC white blood cell, RBC red blood cell, PT prothrombin time, AST aspartate aminotransferases, ALT alanine aminotransferases, ALP alkali phosphatase, LDH lactate dehydrogenase,  $\gamma$ -GTP  $\gamma$ -glutamyltransferase, BUN blood urea nitrogen, CRP C-reactive protein, CK creatinine kinase, NH<sub>3</sub> ammonia

and anticoagulant (warfarin) therapy was administered. The patient had received vaccination against *S. pneumo-niae* after the operation. PT activity was controlled around 50 % before the admission. Enhanced CT on admission showed increased ascites (Fig. 1a) and edematous changes in the large intestine (Fig. 1b). The portal vein was patent, and thrombosis in the portal vein persisted. On the basis of the symptoms and the radiological findings, the patient was considered to have SBP, and doripenem (1.5 g/day)

and vancomycin (VCM, 1.5 g/day) were administered. Although we did not perform the bacterial examination on ascites on admission, *S. pneumoniae* was detected in the blood culture on the following day. Hence, VCM was discontinued and ampicillin/sulbactam (6 g/day) was administered. Antibiotic treatment was maintained for 5 days, and the symptoms disappeared a week after the treatment. Following this, the patient was started on levo-floxacin (500 mg/day) and discharged 10 days after the admission. Creatinine levels improved to the pre-admission levels (0.85 mg/dL) and the PT activity increased to 60 %, leading to re-administration of warfarin. CT obtained a month after the discharge showed that ascites had decreased and the abnormal findings of the large intestine had disappeared (Fig. 1c, d).

#### Discussion

OPSI is characterized by severe distinct or concomitant infections causing pneumonia, meningitis, SBP, and sepsis. The clinical course progresses to coma and death within 24–48 h, due to the high incidence of shock, hypoglycemia, marked acidosis, electrolyte abnormalities, respiratory distress, and disseminated intravascular coagulation [5, 6]. Without the spleen, prompt antibody production against a new antigen is impaired and rapid bacteria proliferation causes increased infection rate of pneumococcal diseases (12–25 times greater than in the population at large) [7].

SBP that occurs in patients with liver cirrhosis has some well-known disease-specific mechanisms. Based on

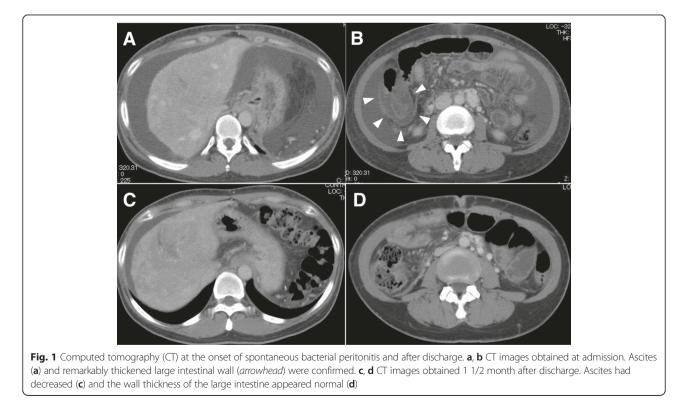

the clinical observations, patients with portal hypertension are prone to develop bacterial translocation that conceivably causes SBP. This translocation is supported by increased levels of lipopolysaccharide which is a surrogate parameter of gram-negative bacteremia [8], bacterial overgrowth in the small bowel [9], and decreased barrier function of the intestine in patients with liver cirrhosis [10]. Our patient had portal hypertension that increased the probability of SBP irrespective of splenectomy. Notably, previous investigations on a substantial number of patients with cirrhosis and ascitic fluid infection revealed that SBP in the patients showed high mortality, and Escherichia coli (61.3 %) and S. pneumoniae (11.3 %) were the most causative organisms. Although we hesitated to draw ascites for bacterial examination due to high risk of intraperitoneal bleeding at the puncture, it turned out that the patient had bacteremia by blood culture test performed on admission. It was found that increased creatinine >1.1 mg/dL and a positive blood culture were independent factors involved in mortality [11]. Our patient had both these factors; however, she recovered without any complications.

To our knowledge, there are no studies conducted on the occurrence of OPSI after vaccination, except one that focused on patients with hematologic disorders [1]. In our case, we considered two probabilities. First, appropriate vaccination might have decreased the severity of OPSI resulting in rapid and remarkable recovery from bacteremia caused by S. pneumoniae. The patient had no immune response-related disorder, although the vaccination was performed after splenectomy. Second, failure of the vaccination might have caused severe infectious state by S. pneumoniae. However, the latter is unlikely to occur in the current case because the patient was not under immunosuppressive state. Patients with cirrhosis or portal hypertension might need a careful follow-up after splenectomy, and a large-scale cohort study of patients with cirrhosis who have undergone splenectomy is necessary to clarify this issue.

#### Conclusions

We encountered a rare case of bacteremia with OPSI caused by *S. pneumoniae* 1 year after splenectomy and subsequent vaccination. However, she recovered without any complications. OPSI due to *S. pneumoniae* even after vaccination should be suspected in patients with splenectomy.

#### Authors' contributions

KH and HO conceived of the study and edited the article. TY supervised the manuscript. Other co-authors participated in its design and coordination and helped to draft the manuscript. All authors read and approved the final manuscript.

#### **Competing interests**

The authors declare that they have no competing interests.

#### Consent

Written informed consent was obtained from the patient for publication of this case report and any accompanying images.

#### **Financial support**

None

#### Author details

<sup>1</sup>Department of Surgery and Science, Graduate School of Medical Sciences, Kyushu University, Maidashi 3-1-1, Higashi-Ku, Fukuoka 812-8582, Japan.
<sup>2</sup>Department of Gastroenterological Surgery, Graduate School of Life Sciences, Kumamoto University, Fukuoka, Japan.

#### Received: 24 December 2015 Accepted: 20 May 2016 Published online: 25 May 2016

#### References

- Waghorn DJ. Overwhelming infection in asplenic patients: current best practice preventive measures are not being followed. J Clin Pathol. 2001;54:214–18.
- Walker W. Splenectomy in childhood: a review in England and Wales, 1960–4. Br J Surg. 1976;63:36–43.
- Di Cataldo A, Puleo S, Li Destri G, Racalbuto A, Trombatore G, Latteri F, et al. Splenic trauma and overwhelming postsplenectomy infection. Br J Surg. 1987;74:343–45.
- Curti AJ, Lin JH, Szabo K. Overwhelming post-splenectomy infection with Plesiomonas shigelloides in a patient cured of Hodgkin's disease. A case report. Am J Clin Pathol. 1985;83:522–24.
- Chaikof EL, McCabe CJ. Fatal overwhelming postsplenectomy infection. Am J Surg. 1985;149:534–39.
- Leonard AS, Giebink GS, Baesl TJ, Krivit W. The overwhelming postsplenectomy sepsis problem. World J Surg. 1980;4:423–32.
- Aavitsland P, Froholm LO, Hoiby EA, Lystad A. Risk of pneumococcal disease in individuals without a spleen. Lancet. 1994;344:1504.
- Seki E, Schnabl B. Role of innate immunity and the microbiota in liver fibrosis: crosstalk between the liver and gut. J Physiol. 2012;590:447–58.
- Bauer TM, Schwacha H, Steinbruckner B, Brinkmann FE, Ditzen AK, Aponte JJ, et al. Small intestinal bacterial overgrowth in human cirrhosis is associated with systemic endotoxemia. Am J Gastroenterol. 2002;97:2364–70.
- Campillo B, Pernet P, Bories PN, Richardet JP, Devanlay M, Aussel C. Intestinal permeability in liver cirrhosis: relationship with severe septic complications. Europ J Gastroenterol Hepatol. 1999;11:755–59.
- Kamani L, Mumtaz K, Ahmed US, Ali AW, Jafri W. Outcomes in culture positive and culture negative ascitic fluid infection in patients with viral cirrhosis: cohort study. BMC Gastroenterol. 2008;8:59.

# Submit your manuscript to a SpringerOpen<sup>®</sup> journal and benefit from:

- Convenient online submission
- Rigorous peer review
- ► Immediate publication on acceptance
- Open access: articles freely available online
- High visibility within the field
- Retaining the copyright to your article

#### Submit your next manuscript at > springeropen.com