CASE REPORT

Open Access



Sphincter-saving resection by cluneal arched skin incision for a gastrointestinal stromal tumor (GIST) of the lower rectum: a case report

Hirofumi Tazawa^{1*}, Yuzo Hirata¹, Yoshio Kuga², Toshihiro Nishida³ and Hideto Sakimoto^{1,4}

Abstract

Background: Planning the surgical strategy for a gastrointestinal stromal tumor (GIST) at the posterior wall of the lower rectum is difficult, as the procedures for the lower rectum are hampered by poor visualization and may cause anal dysfunction or discomfort. We report a novel procedure to resect a submucosal tumor of the rectum.

Case presentation: A 75-year-old woman presented with metrorrhagia. Endovaginal ultrasonography showed a low echoic tumor. Computed tomography showed an enhanced tumor, measuring 5.3 × 4.2 cm, behind the rectum. Magnetic resonance imaging revealed a submucosal tumor of the rectum, measuring 5.3 cm at its greatest dimension. Colonoscopy showed that the distal tumor margin was 1 cm above the dentate line. Core needle biopsy of the tumor revealed the rectal GIST. After receiving neoadjuvant imatinib treatment, the tumor size decreased to 3.5 cm. During the operation, we approached the rectum and resected the posterior rectal wall, including the 3.5 × 3.5 cm tumor with a safety margin, making an arched incision at the buttocks to form a skin flap with the patient in a jackknife position. The histopathological diagnosis was GIST of the rectum. Her anorectal sphincter function was well preserved. No recurrence was seen during the 2-year follow-up.

Conclusions: This novel approach improves the operative field visibility in resecting a tumor with a safety margin and preserves a patient's anorectal sphincter function.

Keywords: Rectal GIST, Cluneal arched skin incision, Sphincter-saving operation

Background

Gastrointestinal stromal tumors (GISTs) occur most often in the stomach (60%) and the small intestine (35%) [1]. GISTs of the colon and rectum constitute <5% of all cases and occur more often in the rectum [2]. Surgery with histologically negative margins is the recommended primary treatment for nonmetastatic GISTs [3]. Neoadjuvant therapy of imatinib, a selective tyrosine kinase inhibitor, for rectal GISTs, with the aim of preserving the anus, is still a challenging therapy that typically takes several months [4]. Planning the surgical strategy for a GIST at the posterior wall of the lower rectum is difficult, as the

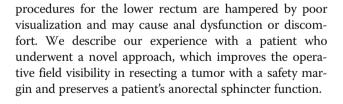

Case presentation

A 75-year-old woman with metrorrhagia visited a gynecology clinic. Transvaginal ultrasound showed a retroperitoneal tumor. She was referred to our hospital for a detailed examination. The results of the laboratory examinations were as follows: white blood cell count, $5660/\text{mm}^3$ (normal range 4500-9000); red blood cell count, $383 \times 10^4/\text{mm}^3$ (normal range 435-555); hemoglobin level, 12.5 g/dL (normal range 13.6-17.0); platelet count,



© The Author(s). 2017 **Open Access** This article is distributed under the terms of the Creative Commons Attribution 4.0 International License (http://creativecommons.org/licenses/by/4.0/), which permits unrestricted use, distribution, and reproduction in any medium, provided you give appropriate credit to the original author(s) and the source, provide a link to the Creative Commons license, and indicate if changes were made.

^{*} Correspondence: thiroes@gmail.com

¹Department of Surgery, Chugoku Rosai Hospital, 1-5-1, Tagaya, Hiro, Kure City, Hiroshima 737-0193, Japan

Full list of author information is available at the end of the article

 26.8×10^4 /mm³ (normal range 14.0–36.0); serum blood urea nitrogen level, 18.6 mg/dL (normal range 8-20); serum creatinine level, 0.46 mg/dL (normal range 0.5-1.2); and tumor marker levels were within the normal ranges (carcinoembryonic antigen, 3.9 ng/mL and CA, 19-9 2.0 U/mL). The laboratory data were within normal limits, instead of demonstrating them. She had no history of serious illnesses, operations, or hospitalizations. Computed tomography (CT) showed an enhanced tumor, measuring 5.3×4.2 cm, behind the rectum (Rb) (Fig. 1a and c). Pelvic magnetic resonance imaging (MRI) detected a well-defined tumor with low T1 and high T2 intensities (Fig. 2a, b). Colonoscopic examination revealed that a submucosal tumor at the posterior rectal wall, and that the distal tumor margin was 1 cm above the dentate line (Fig. 2c). Core needle biopsy of the tumor revealed bundles of spindle cells with positive immunohistochemical staining for c-kit and CD34, but negative for S100 proteins. The pathological findings led to the diagnosis of a rectal GIST. Neoadjuvant therapy was initiated with imatinib 400 mg orally daily to reduce the resection range. The therapy was scheduled for 6 months and would be followed by surgical removal of the remaining tumor. CT at 1 month after starting chemotherapy showed that the tumor size had decreased to 4.5 cm. Unfortunately, 4 months after the initiation of neoadjuvant therapy, the patient developed generalized erythematous papules with severe itching. CT examination and colonoscopy revealed that the tumor size had decreased to 3.5×3.5 cm (Figs. 1b, d, and 2d). The patient underwent a partial sphinctersaving rectal resection with creation of an ileostomy.

The patient was placed in a prone jackknife position on the operating table, with the legs slightly abducted and the buttocks strapped apart using adhesive tapes from the buttocks to the table (Fig. 3a). First, the skin flap was made by a cluneal arched skin incision between the subcutaneous fat and lavatory muscle. We then approached the posterior rectal wall through the side of the gluteus maximus muscle and lavatory muscle of the anus. The Waldeyer's fascia was incised to expose the tumor and the bared rectal wall. The tumor, lifted via digital rectal examination, was extracted with a safety margin (Fig. 3b, d, and e). The rectal wall was closed using the Gambee's method (absorbable suture), with suturing of the muscle layer (3-0 silk) (Fig. 3c). A 19-Fr. soft silastic tube drain was placed near the suture line, and port site closure was completed. A temporary ileostomy was created via laparoscopic surgery.

Histopathological examination revealed that the tumor was located in the muscularis of the rectum, with a negative margin (Fig. 4a), and had widespread central necrosis via effective response from imatinib (Fig. 4b). Microscopic examination showed the tumor was consisted of bundle-like proliferations of spindle-shaped cells (Fig. 4c). The immunohistological findings showed that the tumor cells stained negatively with S100 and SMA and positively with c-kit and CD34; the tumor was diagnosed to be a KIT-positive GIST (Fig. 4d). The

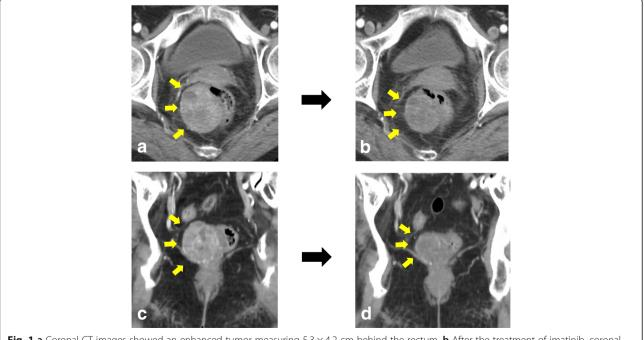

Fig. 1 a Coronal CT images showed an enhanced tumor measuring 5.3×4.2 cm behind the rectum. **b** After the treatment of imatinib, coronal CT images revealed that the tumor size decreased to 3.5 cm. **c** Axial CT images showed an enhanced tumor at the right posterior side of the rectum. **d** After treatment of imatinib, axial CT images revealed that the tumor size decreased to 3.5 cm.

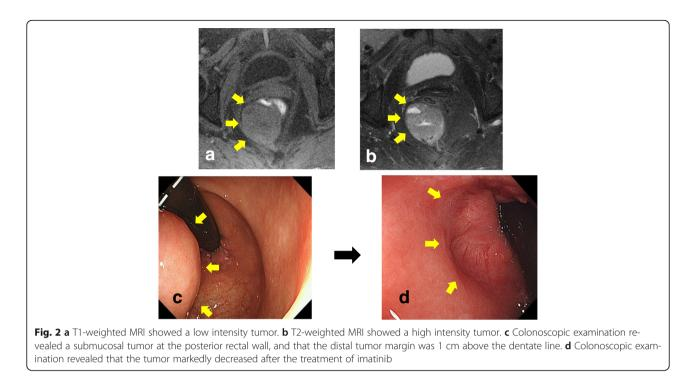

postoperative course was uneventful, and the ileostomy was closed 2 months later. Postoperative anal function was preserved, and the operative scar was fine and inconspicuous (Fig. 5a and b). Neither local recurrence nor distant metastasis was noted during the 2-year follow-up without adjuvant therapy.

Discussion

GISTs are rare but are, nevertheless, the most common mesenchymal neoplasms of the gastrointestinal tract. Mazur and Clark first introduced the term GIST in 1983 that constitute around 1% of all primary gastrointestinal cancers [5]. Specific mutations in the so-called KIT

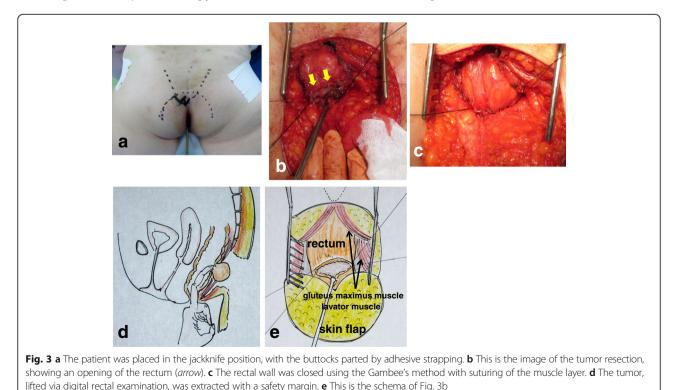

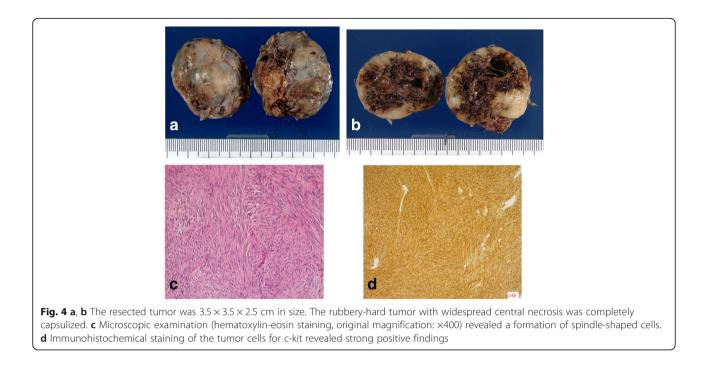

oncogene are the most common cause of the development of this tumor [6]. They can be found in the stomach (51%), jejunum and ileum (36%), and colon and rectum (5–7%), but can also occur extra-gastrointestinally in the mesentery or omentum in rare cases [7, 8]. Size and mitotic activity contribute to the risk estimation for "malignant behavior" of GIST, according to the National Cancer Institute (NCI) consensus classification [3, 4, 9]. Surgery remains the therapy of choice for patients with primary GISTs, with no evidence of metastasis and should be the initial therapy if the tumor is technically resectable and associated with an acceptable morbidity risk [3]. The goal of the operation is complete gross resection with a negative microscopic margin (R0 resection) without bleeding and rupture of the pseudocapsule [10]. Neoadjuvant imatinib treatment is also an option to facilitate functionpreserving surgeries for tumors in the gastro-esophageal junction and rectum [11, 12]. Imatinib Mesylate is an orally administered competitive inhibitor of the tyrosine kinase associated with the KIT protein (stem cell factor receptor), ABL protein, and platelet derived growth factor receptors. Many studies have shown the effectiveness of imatinib in the treatment of GISTs since its first report in 2001 [13]. As for rectal GISTs, several reports demonstrated that neoadjuvant imatinib treatment improved R0 resection rates and decreased the risk of postoperative morbidity [11, 14]. In the National Comprehensive Cancer Network guidelines, it is recommended that neoadjuvant

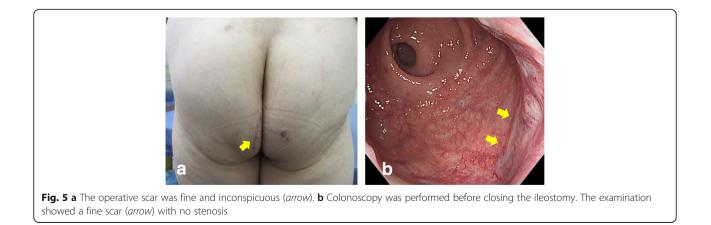

imatinib treatment should be considered if abdominoperineal resection is necessary to achieve a negative resection margin, or if the surgeon feels that multivisceral resection may be required [15]. However, in the restricted space of the pelvis, complete resection of a large rectal GIST is difficult and often necessitates abdominoperineal resection or intersphincteric resection (ISR), with or without adjacent organ resection. Miettinen et al. reported the treatment of 144 cases of anorectal GIST [2]. In this study, the smaller tumors (≤ 2 cm) were typically treated by enucleation only, excluding one case. Tumors that were 2-5 cm were also usually treated with local excision. Large tumors (>5 cm) were commonly removed by abdominoperineal or anterior resection with impairment of the sphincter function (15 primary cases and 2 cases for the treatment of recurrence). There are some reports in the literature describing transanal, transcoccygeal, and transvaginal approaches for the local excision of GISTs located in the lower rectum with the aim of decreasing the morbidity rate. Transanal excision is the most minimally invasive approach; however, there is a limit to the distance from the dentate line. Koscinski et al. reported that transanal excision is appropriate for lesions located at an average distance of 3 cm from the dentate line [16]. Furthermore, whether this procedure is possible is often dominated by the physique of the patient. Bleday indicated that transcoccygeal excision was especially useful for lesions at the posterior rectal wall and appropriate for lesions located at an average distance of 5 cm from the dentate line [17]. However, transcoccygeal excision provides a poor field of view because of its high morbidity rate, such as postoperative fistula occurring in 21% of patients [18]. The choice of local resection that preserves the anal function must result in a negative margin different from the conventional extend operation.

In our case, the 5.3-cm sized tumor situated at the posterior wall of the lower rectum and the distal tumor margin was 1 cm above the dentate line. Neoadjuvant imatinib therapy was scheduled for 6 months as the references which reported, in randomized clinical studies, the cumulative incidence of response almost reached a plateau after treatment for 6-8 months, and disease progression occurred in some patients even in this period [19, 20]. After the administration of imatinib, the tumor size decreased to 3.5 cm. The possible operations for selection were abdominoperineal resection, ISR, or local resection. However, we avoided abdominoperineal resection and ISR to preserve her anal function. The tumor was too large to select the transanal approach for local resection. The typical operation using the posterior approach for rectal tumors is the method reported by Kraske [21]. This method has a straight-line incision because the surgical field view is poorer than that of ours. On the other hand, the surgical field view is clear with anal dysfunction by cutting the sphincter in Mason's method [22]. Finally, we chose the sphincter-saving operation using a cluneal arched skin incision, which has already been reported in Japanese literature [23]. In this case, we performed the operation on the basis of this literature [23]. It is easy to approach the puborectal muscle and external anal sphincter by making a skin flap with an arch-shaped incision at the buttocks. After splitting both sides of the posterior rectum, the tumors lifted from the inside of the rectum were resected with the safety margin. The advantages of this method include preserving the anal function and providing a clear view during the operation. In addition, surgical site infection is prevented as the skin incision in our method is far from the anus.

Conclusions

We describe our experience with the patient who underwent a novel approach that improves the operative field visibility in resecting a tumor with a safety margin and preserves a patient's anorectal sphincter function.

Abbreviations

CT: Computed tomography; GISTs: Gastrointestinal stromal tumors; ISR: Intersphincteric resection; MRI: Magnetic resonance imaging; NCI: National Cancer Institute

Authors' contributions

HT, YH, and HS wrote the manuscript. YK diagnosed this case and performed the chemotherapy. HT and YH performed the operation. TN diagnosed the disease pathologically. All authors conceived the study, participated in its design and coordination, and helped draft the manuscript. All authors read and approved the final manuscript.

Competing interests

The authors declare that they have no competing interests.

Consent for publication

Written informed consent was obtained from the patient for the publication of this case report and any accompanying images. A copy of the written informed consent is available for review by the Editor-in-Chief of this journal.

Author details

¹Department of Surgery, Chugoku Rosai Hospital, 1-5-1, Tagaya, Hiro, Kure City, Hiroshima 737-0193, Japan. ²Department of Internal Medicine, Chugoku Rosai Hospital, 1-5-1, Tagaya, Hiro, Kure City, Hiroshima 737-0193, Japan. ³Department of Diagnostic Pathology, Chugoku Rosai Hospital, 1-5-1, Tagaya, Hiro, Kure City, Hiroshima 737-0193, Japan. ⁴Department of Gastroenterological and Transplant Surgery, Applied Life Sciences, Institute of Biomedical and Health Sciences, Hiroshima 734-8551, Japan.

Received: 14 November 2016 Accepted: 27 December 2016 Published online: 05 January 2017

References

- Miettinen M, Lasota J. Gastrointestinal stromal tumors: review on morphology, molecular pathology, prognosis, and differential diagnosis. Arch Pathol Lab Med. 2006;130(10):1466–78.
- Miettinen M, Furlong M, Sarlomo-Rikala M, Burke A, Sobin LH, Lasota J. Gastrointestinal stromal tumors, intramural leiomyomas, and leiomyosarcomas in the rectum and anus: a clinicopathologic, immunohistochemical, and molecular genetic study of 144 cases. Am J Surg Pathol. 2001;25(9):1121–33.
- Demetri GD, Mehren MV, Antonescu CR, DeMatteo RP, Ganjoo KN, Maki RG, et al. NCCN Task force report: update on the management of patients with gastrointestinal stromal tumors. J Natl Compr Canc Netw. 2010;8 suppl 2:S1–41. quiz S42-44.

- Casali PG, Blay JY. ESMO/CONTICANET/EUROBONET Consensus Panel of Experts Gastrointestinal stromal tumours: ESMO Clinical Practice Guidelines for diagnosis, treatment and follow-up. Ann Oncol. 2010;21 suppl 5:v98–102.
- Mazur MT, Clark HB, Weissmann LB. Gastric stromal tumors reappraisal of histogenesis. Am J Pathol. 1983;7(6):507–19.
- Hirota S, Isozaki K, Moriyama Y, Hashimoto K, Nishida T, Ishiguro S, et al. Gain-of-function mutations of c-kit in human gastrointestinal stromal tumors. Science. 1998;279(5350):577–80.
- Tran T, Davila JA, El-Serag HB. The epidemiology of malignant gastrointestinal stromal tumors: an analysis of 1,458 cases from 1992 to 2000. Am J Gastroenterol. 2005;100(1):162–8.
- Miettinen M, Sarlomo-Rikala M, Lasota J. Gastrointestinal stromal tumors: recent advances in understanding of their biology. Hum Pathol. 1999;30(10):1213–20.
- Fletcher CD, Berman JJ, Corless C, Gorstein F, Lasota J, Longley BJ, et al. Diagnosis of gastrointestinal stromal tumors: a consensus approach. Hum Pathol. 2002;33(5):459–65.
- Chaudhry UI, DeMatteo RP. Advances in the surgical management of gastrointestinal stromal tumor. Adv Surg. 2011;45:197–209.
- Jakob J, Mussi C, Ronellenfitsch U, Wardelmann E, Negri T, Gronchi A, et al. Gastrointestinal stromal tumor of the rectum: results of surgical and multimodality therapy in the era of imatinib. Ann Surg Oncol. 2013;20(2):586–92.
- Staiger WI, Ronellenfitsch U, Kaehler G, Schildhaus HU, Dimitrakopoulou-Strauss A, Schwarzbach MH, et al. The Merendino procedure following preoperative imatinib mesylate for locally advanced gastrointestinal stromal tumor of the esophagogastric junction. World J Surg Oncol. 2008;6:37.
- Joensuu H, Roberts PJ, Sarlomo-Rikala M, Andersson LC, Tervahartiala P, Tuveson D, et al. Effect of the tyrosine kinase inhibitor STI571 in a patient with a metastatic gastrointestinal stromal tumor. N Engl J Med. 2001;344(14):1052–6.
- Machlenkin S, Pinsk I, Tulchinsky H, Ziv Y, Sayfan J, Duek D, et al. The effect of neoadjuvant imatinib therapy on outcome and survival after rectal gastrointestinal stromal tumour. Colorectal Dis. 2011;13(10):1110–5.
- National Comprehensive Cancer Network. NCCN Clinical Practice Guidelines in Oncology. Soft Tissue Sarcoma. Version 1. 2015.
- Koscinski T, Malinger S, Drews M. Local excision of rectal carcinoma notexceeding the muscularis layer. Colorectal Dis. 2003;5(2):159–63.
- 17. Bleday R. Local excision of rectal cancer. World J Surg. 1997;21(7):706–14.
- Christiansen J. Excision of mid-rectal lesions by the Kraske sacral approach. Br J Surg. 1980;67(9):651–2.
- Nishida T, Shirao K, Sawaki A, Koseki M, Okamura T, Ohtsu A, et al. Efficacy and safety profile of imatinib mesylate (ST1571) in Japanese patients with advanced gastrointestinal stromal tumors: a phase II study (STI571B1202). Int J Clin Oncol. 2008;13(3):244–51.
- Debiec-Rychter M, Sciot R, Le Cesne A, Schlemmer M, Hohenberger P, van Oosterom AT, et al. KIT mutations and dose selection for imatinib in patients with advanced gastrointestinal stromal tumours. Eur J Cancer. 2006;42(8):1093–103.
- Kraske P, Perry EG, Hinrichs B. A new translation of professor Dr P. Kraske's Zur Exstirpation Hochsitzender Mastdarmkrebse. 1885. Aust N Z J Surg. 1989;59(5):421–4.
- 22. Mason AY. Surgical access to the rectum—a transsphincteric exposure. Proc R Soc Med. 1970;63(suppl):91–4.
- Nagata J, Hirabayashi S, Ohnishi E, Nakanishi K, Ohya H, Fukumoto R, et al. A case of rectal gist performed sphincter saving operation by cluneal arched skin incision. Jpn J Gastroenterol Surg. 2010;43(1):128–33.

Submit your manuscript to a SpringerOpen[®] journal and benefit from:

- Convenient online submission
- Rigorous peer review
- Immediate publication on acceptance
- Open access: articles freely available online
- High visibility within the field
- Retaining the copyright to your article

Submit your next manuscript at > springeropen.com