

CASE REPORT Open Access



# Emergency thoracic aortic stent grafting for acute complicated type B aortic dissection after a previous abdominal endovascular aneurysm repair

Ryosuke Yoshiga, Koichi Morisaki, Yutaka Matsubara, Keiji Yoshiya, Kentaro Inoue, Daisuke Matsuda, Yukihiko Aoyagi, Shinichi Tanaka, Jun Okadome, Takuya Matsumoto\* and Yoshihiko Maehara

#### **Abstract**

We report a case of acute type B aortic dissection with the complication of bowel ischemia and abdominal stent graft compression treated by emergency thoracic aortic stent grafting after endovascular aneurysm repair (EVAR) for abdominal aortic aneurysm (AAA). A 69-year-old male was admitted to our hospital for sudden thoraco-abdominal pain. He had past treatment history of EVAR for AAA half a year ago. A computed tomography (CT) showed acute type B aortic dissection, and conservative treatment was initially performed. Three days after occurrence of aortic dissection, worsened abdominal pain and melena were observed. CT showed that the true lumen and abdominal stent graft was compressed by the false lumen. Emergency thoracic endovascular repair (TEVAR) was performed to close the entry tear. After the operation, the image views and the symptoms were improved. The state was still stable 6 months later. TEVAR for acute type B aortic dissection can become one of the effective treatments.

Keywords: TEVAR; Complicated dissection

## **Background**

Complicated acute type B aortic dissection is a lethal disorder that requires emergency treatment [1, 2]. Recently, the effectiveness of treatment by thoracic stent grafting has been reported [3, 4]. We herein report a case of acute type B aortic dissection complicated by bowel ischemia and abdominal stent graft compression that was treated by emergency thoracic aortic stent grafting after a previous endovascular aneurysm repair (EVAR) for an abdominal aortic aneurysm.

#### **Case presentation**

A 69-year-old male with hypertension and diabetes mellitus complained of sudden thoraco-abdominal pain. He had a treatment history of endovascular aneurysm repair (EVAR) with ENDURANT II bifurcated AAA stent graft systems (Medtronic, Inc., Minneapolis, MN, USA) for an

abdominal aortic aneurysm 6 months previously. A computed tomography (CT) scan showed acute type IIIb aortic dissection, which occurred from distal of the left subclavian artery to the renal artery. Conservative treatment was initially performed in another hospital. Three days after the occurrence of aortic dissection, worsened abdominal pain and melena were observed. CT showed that the true lumen was compressed by the false lumen (Fig. 1), especially at the level of the celiac artery (CA) (Fig. 1c). The abdominal stent graft was compressed by the false lumen, and superior mesenteric artery (SMA) was obstructed (Fig. 1d). He was transferred to our hospital immediately. On this admission, the abdominal pain was improved and the pulse of the bilateral femoral arteries was normal. However, ischemia of the left lower leg gradually occurred. Therefore, emergency thoracic endovascular repair (TEVAR) was performed to close the entry tear.

Under general anesthesia, Gore TAG (TGU373715), W.L. Gore & Associates, Inc., DE, USA) was deployed just distal of the left common carotid artery and left



<sup>\*</sup> Correspondence: takum@surg2.med.kyushu-u.ac.jp Department of Surgery and Science, Graduate School of Medical Sciences, Kyushu University Maidashi3-1-1, Higashi-ku, Fukuoka 812-8582, Fukuoka, Japan

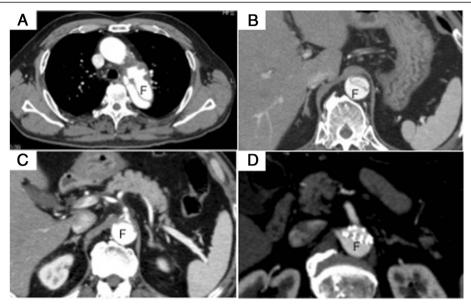

Fig. 1 Preoperative CT images of aorta. The true lumen and the abdominal stent graft are compressed by the false lumen. "F" indicates false lumen. a CT image of thoracic aorta. b CT image of abdominal aorta. c CT image at the level of the celiac artery. d CT image at the level of the deformed previously abdominal stent graft (ENDURANT). Superior mesenteric artery (SMA) is shown with poor contrast effects suggesting SMA occlusion

subclavian artery was embolized with an AMPLATZER Vascular Plug (9-PLUG-016, ST. Jude Medical, MN, USA). The left leg of the abdominal stent graft, which was implanted previously, was occluded by thrombus due to compression by the false lumen. Additional stent graft (ENDURANT II, ETLW1624C124EJ, Medtronic, MN, USA) implantation into the left leg of the abdominal stent graft and deployment of E-LUMINEXX (ZVM14060, C.R. Bard, NJ, USA) and Epic (39200-10607, Boston Scientific, MA, USA) were performed.

The abdominal pain and ischemia of the left leg were improved following the emergency operation. Postoperative CT at 6 months later showed the false lumen was partially thrombosed without any dilatation of the false lumen (Fig. 2).

#### Discussion

Complicated type B aortic dissection is a lethal disorder, which requires immediate endovascular or surgical treatment. The present case had acute type B aortic dissection with ischemia of the bowel and lower extremity after previous EVAR, and we treated it by thoracic stent graft to close entry and false lumen.

We experienced very rare case of complicated type B aortic dissection with the deformation of abdominal stent graft. It seemed that radial force of previous abdominal stent graft was lower than the pressure of false lumen. The true lumen was expanded and the blood flow of CA and SMA were improved by entry closure with thoracic stent graft (Gore TAG). However,

the blood flow of lower limb was not improved, and deformed previous abdominal stent graft was remained. Thus, additional implantations of abdominal stent graft and bare metal stents were consequently needed. Considering these situations, the pressure of false lumen would be too high, and bare metal stent may be necessary in case of persistent malperfusion after entry closure.

Recently, endovascular treatment has become more common, and several reports have shown the efficacy of TEVAR according to preferred operative mortality compared to open repair [2, 3]. Fattori et al. demonstrated that the operative mortality and complication were 33.9 and 40 % in open surgery compared to 10.6 and 20 % in TEVAR [4], respectively. Another report showed that the 30-day mortality rate was 17.5 % in open repair and 10.2 % in TEVAR [5].

In the present case, CA, SMA, and lower leg malperfusion occurred due to compression of the true lumen by the false lumen. The patient had symptoms due to CA, SMA, and leg obstruction that needed prompt revascularization. Entry tear was detected distal of the left subclavian artery, so we thought stent graft could close entry to reduce false lumen. Several reports showed the efficacy of entry closure by a stent graft in cases of complicated type B aortic dissection [4, 6]. Therefore, we thought the stent graft was appropriate treatment compared to open repair.

After TEVAR, the blood flow of CA and SMA was improved; however, ischemia of the left leg remained with compressed previous abdominal stent graft.

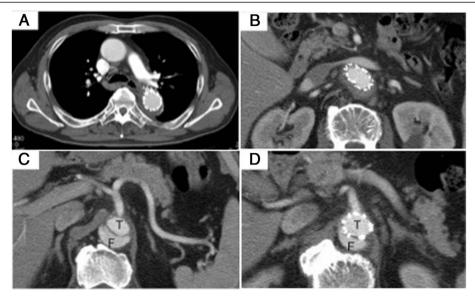

**Fig. 2** Postoperative CT images of aorta at 6 months later. Compressions of the true lumen and the abdominal stent graft are improved. The false lumen is partially thrombosed without any dilatation of the false lumen. "F" indicates false lumen. "T" indicates true lumen. **a** CT image of thoracic aorta. **b** CT image of abdominal aorta. **c** CT image at the level of the celiac artery. **d** CT image at the level of the expanded previously abdominal stent graft (ENDURANT). Superior mesenteric artery (SMA) is shown with good contrast effects suggesting improved the blood flow of SMA

Implantation of the left leg with the abdominal stent graft was unable to improve the blood flow of the left lower limb. To increase the radial force, self-expandable nitinol stents (E-LUMINEXX and Epic) were implanted into the left leg, which successfully improved the blood flow of the left lower limb. Considering compression of the abdominal stent graft by dissection, there may be cases in which entry closure is insufficient treatment for type B dissection with CA, SMA, and leg obstruction. On the other hand, physicians should be attentive to the enlargement of dissection by implantation of stents.

The patient's symptoms were improved after the operation, and postoperative CT showed good CA, SMA, and legs blood flow; however, the false lumen was patent without increase. Entry closure by a stent graft can be effective; however, the preventive benefit of an aneurysm rupture remains unclear. After treatment of TEVAR, approximately 25 % of the patients require reintervention due to endoleaks and increasing false lumens in size [7–9]. Furthermore, a ruptured false lumen was found to be an independent risk factor for the long-term survival [10]. Therefore, patients with a patent false lumen should be followed up carefully.

The percentage of thrombosed false lumen is approximately 31–79 % of previous reports [6, 11, 12]. Regarding the thrombus formation of a false lumen after entry closure, within 6 months from the onset of dissection, the false lumen reduced in size [13, 14]. Therefore, the preferred treatment seems to be entry closure by a stent graft within 6 months compared to after 6 months from

the aortic dissection. However, the risk factor for a patent false lumen in acute complicated type B aortic dissection remains unclear.

Entry closure by TEVAR for complicated acute type B aortic dissection is thus considered to be effective; however, several problems can occur in cases which required reintervention. Further studies must be performed to determine the long-term outcomes and risk factors for reintervention.

# **Conclusions**

We experienced very rare case of complicated type B aortic dissection with the deformation of abdominal stent graft. Entry closure with thoracic stent grafting was an effective treatment for acute type B aortic dissection with celiac artery, superior mesenteric artery, and lower leg malperfusion. Careful follow-up is needed in the case of a patent false lumen.

### Consent

Written informed consent was obtained from the patient for publication of this case report and any accompanying images. A copy of the written consent is available for review by the Editor-in-Chief of this journal.

#### Abbreviations

AAA: abdominal aortic aneurysm; CA: celiac artery; CT: computed tomography; EVAR: endovascular aneurysm repair; SMA: superior mesenteric artery; TEVAR: thoracic endovascular repair.

# Competing interests

The authors declare that they have no competing interests.

#### Authors' contributions

RY, KM, and YuM wrote the manuscript. KM and TM treated patient and performed the operation. KY, KI, DM, YA, ST, and JO performed the follow-up of the patient. TM and YoM performed total organization of writing the manuscript. All authors read and approved the final manuscript.

#### Authors' information

RY, KY, YuM, KI, DM, YA, ST, and JO are students of graduated school of Kyushu University. They do not have qualifications of a medical specialist. KM is an assistant instructor of Department of Surgery and Science, Graduate School of Medical Sciences, Kyushu University. He has the qualifications of a surgery specialist and cardiovascular surgery specialist.

TM is a lecturer of Department of Surgery and Science, Graduate School of Medical Sciences, Kyushu University. He has the qualifications of a surgery specialist, surgery training instructor, cardiovascular surgery specialist, and cardiovascular surgery training instructor.

YoM is a professor of Department of Surgery and Science, Graduate School of Medical Sciences, Kyushu University. He has the qualifications of a surgery specialist and surgery training instructor.

#### Acknowledgements

None.

Received: 11 May 2015 Accepted: 1 October 2015 Published online: 07 October 2015

#### References

- Tsai TT, Fattori R, Trimarchi S, Isselbacher E, Myrmel T, Evangelista A, et al. Long-term survival in patients presenting with type B acute aortic dissection: insights from the International Registry of Acute Aortic Dissection. Circulation. 2006;114:2226–31.
- Suzuki T, Mehta RH, Ince H, Nagai R, Sakomura Y, Weber F, et al. International Registry of Aortic Dissection. Clinical profiles and outcomes of acute type B aortic dissection in the current era: lessons from the International Registry of Aortic Dissection (IRAD). Circulation. 2003;108:312–7.
- Zeeshan A, Woo EY, Bavaria JE, Fairman RM, Desai ND, Pochettino A, et al. Thoracic endovascular aortic repair for acute complicated type B aortic dissection: superiority relative to conventional open surgical and medical therapy. J Thorac Cardiovasc Surg. 2010;140:109–15.
- Fattori R. Complicated acute type B dissection: Is surgery still the best option? A report from the International Registry of Acute Aortic Dissection. I Am Coll Cardiol Interv. 2008:1:395–402.
- Hogendoorn W, Hunink MG, Schlösser FJ, Moll FL, Sumpio BE, Muhs BE. Endovascular vs. open repair of complicated acute type B aortic dissections. J Endovasc Ther. 2014;21:503–14.
- Dake MD, Kato N, Mitchell RS, Semba CP, Razavi MK, Shimono T, et al. Endovascular stent-graft placement for the treatment of acute aortic dissection. N Engl J Med. 1999;340:1546–52.
- Hanna JM, Andersen ND, Ganapathi AM, McCann RL, Hughes GC. Five-year results for endovascular repair of acute complicated type B aortic dissection. J Vasc Surg. 2014;59:96–106.
- Ehrlich MP, Rousseau H, Heijmen R, Piquet P, Beregi JP, Nienaber CA, et al. Midterm results after endovascular treatment of acute, complicated type B aortic dissection: the Talent Thoracic Registry. J Thorac Cardiovasc Surg. 2013;145:159–65.
- Minami T, Imoto K, Uchida K, Yasuda S, Karube N, Suzuki S, et al. Mid-term outcomes of acute type B aortic dissection in Japan single center. Ann Thorac Cardiovasc Surg. 2013;19:461–7.
- Ruan ZB, Zhu L, Yin YG, Chen GC. Risk factors of early and late mortality after thoracic endovascular aortic repair for complicated Stanford B acute aortic dissection. J Card Surg. 2014;29:501–6.
- Lombardi JV, Cambria RP, Nienaber CA, Chiesa R, Teebken O, Lee A, et al. Prospective multicenter clinical trial (STABLE) on the endovascular treatment of complicated type B aortic dissection using a composite device design. J Vasc Surg. 2012;55:629–40.

- Dialetto G, Covino FE, Scognamiglio G, Manduca S, Della Corte A, Giannolo B, et al. Treatment of type B aortic dissection: endoluminal repair or conventional medical therapy? Eur J Cardiothorac Surg. 2005;27:826–30.
- Kato M, Matsuda T, Kaneko M, Kuratani T, Mizushima T, Seo Y, et al. Outcomes of stent-graft treatment of false lumen in aortic dissection. Circulation. 1998:98:305–11.
- Kato M, Kuratani T. The history and current status of thoracic endovascular aneurysm repair in Japan. J Cardiovasc Surg. 2008;49:503–10.

# Submit your manuscript to a SpringerOpen<sup>®</sup> journal and benefit from:

- ► Convenient online submission
- ► Rigorous peer review
- ► Immediate publication on acceptance
- ► Open access: articles freely available online
- ► High visibility within the field
- ► Retaining the copyright to your article

Submit your next manuscript at ▶ springeropen.com