# CORRECTION

**Open Access** 

# Correction: Ectopic bile duct concomitant with gastric ulcer hemorrhage: report of a case

Yuiko Nagasawa<sup>1\*</sup>, Masayuki Ohta<sup>1</sup>, Yuki Shitomi<sup>1</sup>, Hiroshi Satoh<sup>1</sup> and Masanori Aramaki<sup>1</sup>

# Correction: Surgical Case Reports (2024) 10:63 https://doi.org/10.1186/s40792-024-01867-0

Following publication of the original article [1], the authors reported a mistake in Fig. 4. Due to a typesetting error, the "Stomach (Antrum)" was blurred in Fig. 4.

The original Fig. 4 was:

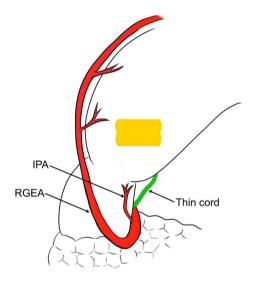

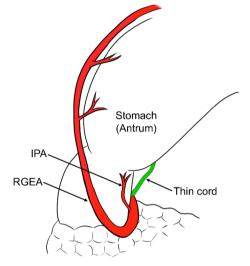

The original article [1] has been updated.

Published online: 07 April 2024

### Reference

1. Nagasawa Y, Ohta M, Shitomi Y, Satoh H, Aramaki M. Ectopic bile duct concomitant with gastric ulcer hemorrhage: report of a case. Surg Case Rep. 2024;10:63. https://doi.org/10.1186/s40792-024-01867-0.

# **Publisher's Note**

Springer Nature remains neutral with regard to jurisdictional claims in published maps and institutional affiliations.

# The correct Fig. 4 should read:

The original article can be found online at https://doi.org/10.1186/s40792-024-01867-0.

### \*Correspondence:

Yuiko Nagasawa

### y-nagasawa@oita-u.ac.jp

<sup>1</sup> Department of Surgery, Oita Oka Hospital, 3-7-11 Nishitsurusaki, Oita, Japan



© The Author(s) 2024. **Open Access** This article is licensed under a Creative Commons Attribution 4.0 International License, which permits use, sharing, adaptation, distribution and reproduction in any medium or format, as long as you give appropriate credit to the original author(s) and the source, provide a link to the Creative Commons licence, and indicate if changes were made. The images or other third party material in this article are included in the article's Creative Commons licence, unless indicated otherwise in a credit line to the material. If material is not included in the article's Creative Commons licence and your intended use is not permitted by statutory regulation or exceeds the permitted use, you will need to obtain permission directly from the copyright holder. To view a copy of this licence, visit http://creativecommons.org/licenses/by/4.0/.