CASE REPORT Open Access



Laparoscopy endoscopy cooperative surgery for gastric plexiform fibromyxoma: a case report

Yoshikage Inoue^{1†}, Shutaro Gunji^{1†}, Kazutaka Obama^{1*}, Hiroshi Okabe² and Yoshiharu Sakai¹

Abstract

Background: Gastric submucosal tumors are commonly treated by partial resection under laparoscopy. However, the surgical resection of gastric submucosal tumors sometimes causes deformation of the stomach, especially in the case of intraluminal tumors located near the pylorus or esophagogastric junction. Such deformations can result in impaired diet intake and reduced quality of life. Laparoscopic endoscopic cooperative surgery has been developed to overcome these problems. This is the first report to describe a case of gastric plexiform fibromyxoma, a rare gastric submucosal tumor, that was successfully resected by laparoscopic endoscopic cooperative surgery.

Case presentation: A 36-year-old Japanese woman presented with epigastric pain and anemia. Gastrointestinal endoscopy revealed a submucosal tumor in the gastric antrum. Because a definitive diagnosis could not be obtained and the tumor was located near the pylorus, we performed laparoscopic endoscopic cooperative surgery as diagnostic therapy. The postoperative course was favorable with no complications, such as delayed gastric emptying or outlet obstruction. The tumor was pathologically diagnosed as gastric plexiform fibromyxoma.

Conclusions: Laparoscopic endoscopic cooperative surgery is a useful approach for diagnostic therapy for rare submucosal tumors to avoid the deformation of the stomach, especially when the tumor is located near the pylorus.

Background

Laparoscopic endoscopic cooperative surgery (LECS) was first introduced by Hiki et al. [1] to determine the appropriate resection line for gastric submucosal tumors (SMTs) by applying the endoscopic submucosal dissection (ESD) technique. An appropriate resection line with a minimal surgical margin can reduce the size of the defect in the gastric wall, which can prevent deformation of the stomach. Subsequently, LECS has mainly been applied to the resection of gastrointestinal stromal tumors (GISTs), because they do not require large surgical margins.

The great majority of gastric mesenchymal tumors are GISTs, which present with immunopositivity for CD34 or c-kit (CD117) and mutations in the *KIT* gene. Although advances in molecular pathology have made definitive diagnoses easier to obtain [2–4], in the case of tumors other than GISTs, some tumors remain difficult to diagnose because of their rarity and the possibility of a wide range of differential diagnoses. However, an accurate diagnosis is essential since the clinical course or prognosis differs among various tumors [5].

The tumor in this report was diagnosed as a plexiform fibromyxoma, which is a rare type of mesenchymal tumor. It is a benign tumor that has recently been defined as a multinodular myxoid tumor involving the

¹Department of Surgery, Kyoto University Graduate School of Medicine, Yoshida Konoecho, Sakyo-ku, Kyoto-shi, Kyoto, Japan Full list of author information is available at the end of the article



^{*} Correspondence: kobama@kuhp.kyoto-u.ac.jp

[†]Equal contributors

gastric antrum with a peculiar plexiform growth pattern, myxoid stroma, prominent vasculature, and spindle cells with myofibroblastic differentiation [6, 7]. Since Takahashi et al. first described this tumor in 2007, only 25 cases have been reported in the literature [5–13].

Here, we present a case of a rare gastric submucosal tumor, plexiform fibromyxoma, that was successfully resected by LECS. We also discuss the clinical advantages of LECS in resecting gastric SMTs that are located in the vicinity of the pylorus as well as the characteristics of plexiform fibromyxoma.

Case presentation

A 36-year-old woman presented with epigastric pain and anemia. Gastrointestinal endoscopy revealed an elevated mucosal lesion with linear ulceration in the anterior wall of the gastric antrum, located very close to the pylorus (Fig. 1a). A definitive diagnosis could not be obtained, even with an incisional biopsy. She was referred to our hospital for further investigation and treatment.

The patient's medical history and family history were noncontributory. Laboratory evaluation, including tumor marker levels, showed results within the

normal range except for the presence of anemia. Endoscopic ultrasonography showed a heterogeneous echoic tumor in the submucosal layer not involving the muscularis propria (Fig. 1b). Computed tomography (CT) showed a nodular soft tissue mass in the gastric antrum, with no apparent metastatic lesions. There was no significant uptake of ¹⁸F-fluorodeoxyglucose into the tumor on a positron emission tomography/CT scan (Fig. 1c, d).

The results were inconclusive for excluding malignant potential of the tumor. Additionally, resection with ESD technique was difficult to perform, given the high risk of perforation during the procedure. Under the presumption that the tumor was a GIST, schwannoma, or other types of submucosal tumors, we sought to achieve a definitive diagnosis by radical resection for total biopsy with minimal margins. Among the various surgical procedures, we chose LECS, with more than usual caution on the prevention of gastric juice leakage into the intraperitoneal cavity (Fig. 2a, b). LECS was performed as described by Hiki et al. [1]. Briefly, it is executed in three main parts. First, the endoscopist marks the smallest negative margin around the tumor using the ESD

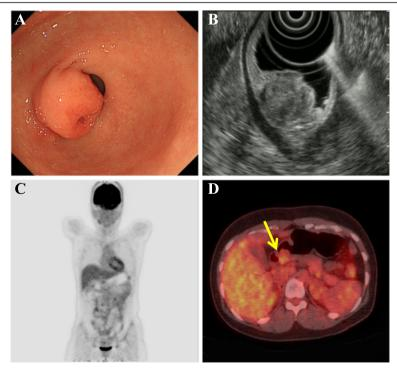

Fig. 1 a Upper gastrointestinal endoscopy revealed an elevated mucosal lesion in the pyloro-antral region with erosive changes. **b** Endoscopic ultrasonography revealed a heterogeneous tumor measuring 20 mm that was not connected to the muscularis propria of the stomach. **c**, **d** A positron emission tomography/computed tomography scan did not show significant uptake of ¹⁸F-fluorodeoxyglucose into the tumor (*arrow*)

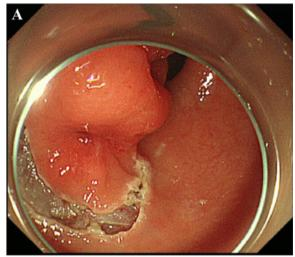

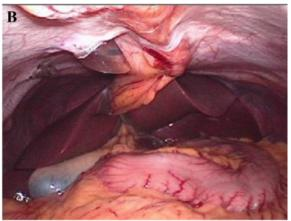

Fig. 2 a Circumferential marking of the tumor using the endoscopic submucosal dissection technique with an insulation-tipped knife. **b** The tumor did not show any changes on the gastric wall

technique. Second, the submucosal incision is extended toward the serosa passing through the muscularis propria, resulting in a small artificial perforation. Finally, a surgeon resects the tumor laparoscopically with the guidance of the endoscope and surgical marks. The defect in the gastric wall is then closed either with the continuous hand-sewn technique or using linear staples. We chose the continuous hand-sewn technique, because a portion of the suture line was on the pylorus.

The resected specimen appeared as a gray white solid tumor, measuring $25 \times 22 \times 20$ mm (Fig. 3a, b), with negative margins. The tumor was located in the lamina propria mucosae and protruded into the muscularis propria, showing no necrosis or lymphovascular invasion. Histopathological examination revealed

partial dense collagenous matrices and networks of fine capillary-caliber blood vessels, showing infiltration of lymphocytes, plasma cells, and mast cells. The tumor demonstrated lobular or fused nodular growth of spindle cells without atypical cytology, with abundant alcian blue-positive myxoid extracellular matrix (Fig. 3c, d).

After the confirmation of the diagnosis and the decision that additional treatments were unnecessary, the patient was discharged on postoperative day 8 with no complications, such as delayed gastric emptying or outlet obstruction. She has been followed in the outpatient clinic and shown no signs of recurrence or metastasis. No distortion of the stomach was evident on endoscopy (Fig. 4).

Conclusions

Gastric plexiform fibromyxomas are usually resected by partial gastrectomy or distal gastrectomy, except for a rare sessile polypoid case reported by Kang et al. [8, 9]. As in the case of GISTs, this rare, benign tumor can be resected with minimal surgical margins since no cases of recurrence or metastasis have been reported to date. However, the indication of resection for this tumor remains unclear because of its benign character and rarity. In the present case, because we could not make a definitive diagnosis of this gastric SMT before surgery, the most appropriate option was radical resection of the tumor for total biopsy to exclude the malignant potential of this SMT.

A major issue associated with surgery for gastric SMTs is the difficulty in determining an appropriate dissection line, especially for small intraluminal tumors. In our case, because the tumor was intraluminal and measured only 2 cm in diameter, we were unable to detect the location of the tumor using laparoscopy alone. Dissection without accurate detection of the tumor extent may result in excessive resection of the gastric wall, leading to deformation of the stomach and impaired gastric function. In particular, such effects are exacerbated in the case of tumors located near the pylorus or esophagogastric junction. Among the operative procedures developed to overcome these problems, LECS confers the advantage of direct observation of the tumor and, consequently, the precise determination of surgical margins. In recent years, its applications have broadened not only to gastric submucosal tumors but also to early gastric carcinomas that are difficult to resect with ESD [14].

Takahashi et al. first reported two cases showing a plexiform angiomyxoid myofibroblastic tumor in 2007 [7]. Miettinen et al. proposed the alternative

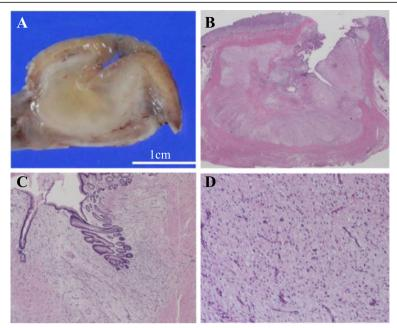

Fig. 3 a Gross appearance of the tumor showed a submucosal tumor with ulceration. The cross-sectional examination showed a gray white tumor with a clear boundary. **b** Hematoxylin and eosin staining showed lobulated or fused multinodular growth. **c** Low-power field: the tumor was located in the lamina propria mucosae and protruded into the muscularis propria. **d** High-power field: bland spindle cell proliferation with myxoid stroma and prominent vasculature was noted

name of plexiform fibromyxoma in 2009 [6], which was accepted by the WHO Classification of Tumours of the Digestive System. Plexiform fibromyxoma and plexiform angiomyxoid myofibroblastic tumor are closely related entities showing variable fibroblastic-myofibroblastic differentiation [6, 10, 11]. The clinical presentation is generally similar to that of GISTs, with

Fig. 4 Follow-up endoscopy showed no significant gastric deformity, with minimal involvement of scar tissues on the pylorus (*arrow*)

gastrointestinal bleeding being the most common symptom. In some cases, pyloric obstruction with weight loss may be noted. Miettinen et al. reported that they found 12 cases of this tumor among over 4200 mesenchymal tumors at various gastrointestinal sites, and all of them were located in the gastric antrum. They assumed that this fact may be related to an anatomically restricted progenitor cell population [6].

In the present case, tumor resection for total biopsy using LECS led to the correct diagnosis without impairing the patient's quality of life. With the correct diagnosis, we were able to choose the appropriate treatment, avoiding unnecessary therapy. Our results suggest that LECS is a useful procedure for achieving a definitive diagnosis for rare submucosal tumors such as plexiform fibromyxoma, which cannot be easily diagnosed before surgery.

Abbreviations

CT: Computed tomography; ESD: Endoscopic submucosal dissection; FDG: ¹⁸F-fluorodeoxyglucose; GIST: Gastrointestinal stromal tumors; LECS: Laparoscopy endoscopy cooperative surgery; PET: Positron emission tomography; SMT: Submucosal tumor

Acknowledgements

Drs. Shinichi Miyamoto and Yasumasa Ezoe performed the endoscopic procedure. Drs. Manabu Kurosawa and Naomi Matsuzaki made the pathological diagnosis of plexiform fibromyxoma.

Authors' contributions

YI and SG drafted, revised, and finalized the manuscript for submission. KO revised it critically. KO and HO were involved in the management of the patient. All authors read and approved the final manuscript.

Competing interests

The authors declare that they have no competing interests.

Consent for publication

Written informed consent was obtained from the patient for the publication of this case report and any accompanying images.

Author details

¹Department of Surgery, Kyoto University Graduate School of Medicine, Yoshida Konoecho, Sakyo-ku, Kyoto-shi, Kyoto, Japan. ²Department of Surgery, Otsu Municipal Hospital, 2-9-9, Motomiya, Otsu-shi, Shiga, Japan.

Received: 1 September 2016 Accepted: 26 October 2016 Published online: 29 October 2016

References

- Hiki N, Yamamoto Y, Fukunaga T, Yamaguchi T, Nunobe S, Tokunaga M, Miki A, Ohyama S, Seto Y. Laparoscopic and endoscopic cooperative surgery for gastrointestinal stromal tumor dissection. Surgical Endoscopy Interventional Techniques. 2008;22(7):1729–35.
- Erlandson RA, Klimstra DS, Woodruff JM. Subclassification of gastrointestinal stromal tumors based on evaluation by electron microscopy and immunohistochemistry. Ultrastruct Pathol. 1996;20(4):373–93.
- 3. Hirota S, Isozaki K, Moriyama Y, Hashimoto K, Nishida T, Ishiguro S, Kawano K, Hanada M, Kurata A, Takeda M, Muhammad Tunio G, Matuszawa Y, Kanakura Y, Shinomura Y, Kitamura Y. Gain-of-function mutations of c-kit in human gastrointestinal stromal tumors. Science. 1998;279(5350):577–80.
- Nishida T, Hirota S. Biological and clinical review of stromal tumors in the gastrointestinal tract. Histol Histopathol. 2000;15(4):1293–301.
- Fukunaga M. Gastric fibromyxoma, a distinct entity of pure fibroblastic tumor—an ultrastructural study. APMIS. 2004;112(4–5):304–8.
- Miettinen M, Makhlouf HR, Sobin LH, Lasota J. Plexiform fibromyxoma: a distinctive benign gastric antral neoplasm not to be confused with a myxoid GIST. Am J Surg Pathol. 2009;33(11):1624–32.
- Takahashi Y, Shimizu S, Ishida T, Aita K, Fukusato T, Mori S. Plexiform angiomyxoid myofibroblastic tumor of the stomach. Am J Surg Pathol. 2007;31(5):724–8.
- Kang Y, Jung W, Do IG, Lee EJ, Lee MH, Kim KM, Choi J. Plexiform angiomyxoid myofibroblastic tumor of the stomach: report of two cases and review of the literature. Korean J Pathol. 2012;46(3):292–6.
- Kim A, Bae YK, Shin HC, Choi JH. Plexiform angiomyxoid myofibroblastic tumor of the stomach: a case report. J Korean Med Sci. 2011;26(11):1508–11.
- Rau TT, Hartmann A, Dietmaier W, Schmitz J, Hohenberger W, Hofstaedter F, Katenkamp K. Plexiform angiomyxoid myofibroblastic tumour: differential diagnosis of gastrointestinal stromal tumour in the stomach. J Clin Pathol. 2008;61(10):1136–7.
- 11. Sing Y, Subrayan S, Mqadi B, Ramduak PK, Reddy J, Moodley MS, Bux S. Gastric plexiform angiomyxoid myofibroblastic tumor. Pathol Int. 2010;60(9):621–5.
- Wang WY, Li JN, Li GD. Plexiform angiomyxoid myofibroblastic tumour of the gastric fundus: successful diagnosis and treatment by endoscopy. J Clin Pathol. 2010;63(6):569–70.
- 13. Takahashi Y, Suzuki M, Fukusato T. Plexiform angiomyxoid myofibroblastic tumor of the stomach. World J Gastroenterol. 2010;16(23):2835–40.
- Nunobe S, Hiki N, Gotoda T, Murao T, Haruma K, Matsumoto H, Hirai T, Tanimura S, Sano T, Yamaguchi T. Successful application of laparoscopic and endoscopic cooperative surgery (LECS) for a lateral-spreading mucosal gastric cancer. Gastric Cancer. 2012;15(3):338–42.

Submit your manuscript to a SpringerOpen journal and benefit from:

- ► Convenient online submission
- ► Rigorous peer review
- ► Immediate publication on acceptance
- ► Open access: articles freely available online
- ► High visibility within the field
- ► Retaining the copyright to your article

Submit your next manuscript at ▶ springeropen.com